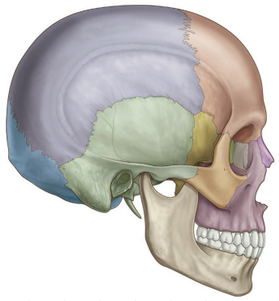

sup. Nuchal line

S Skin **C** cT **A** Apponeurosis **L** Loose cT **P** Periosteum

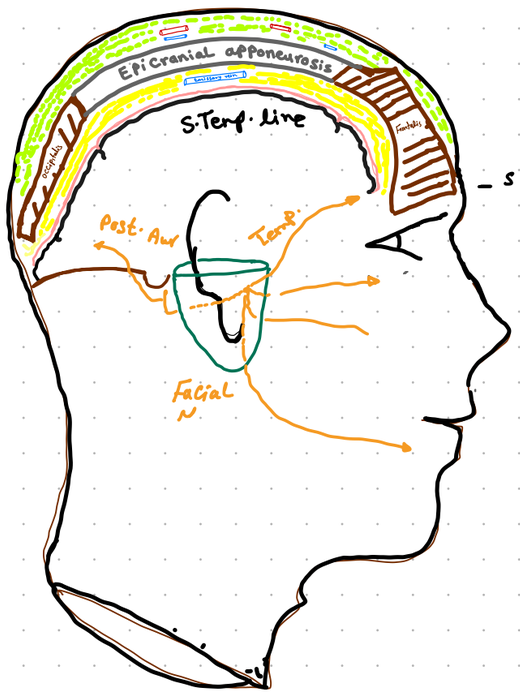

upra orbital margin
+ eye brow

wrinkles
↑ eye brow

Occipitofrontalis

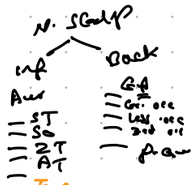

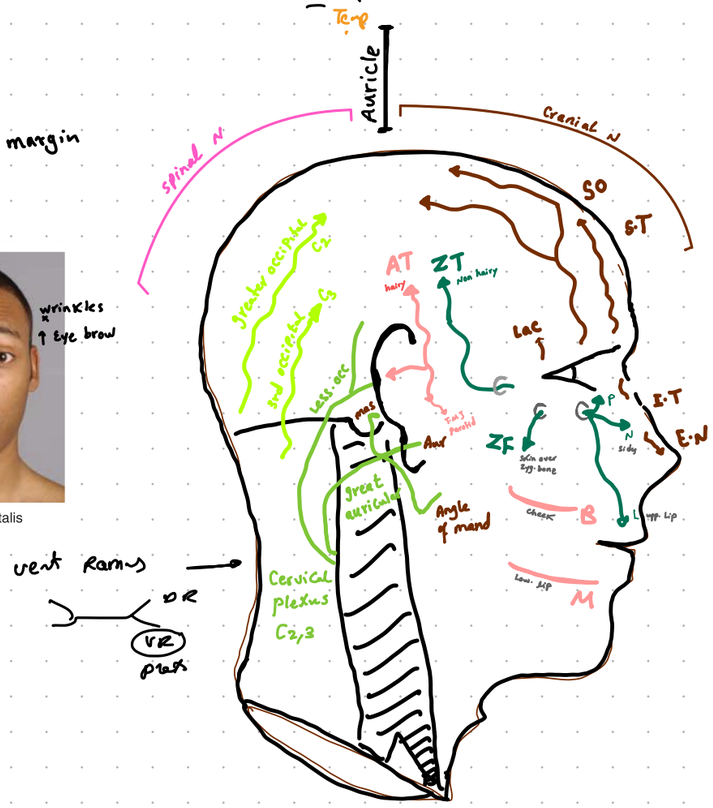

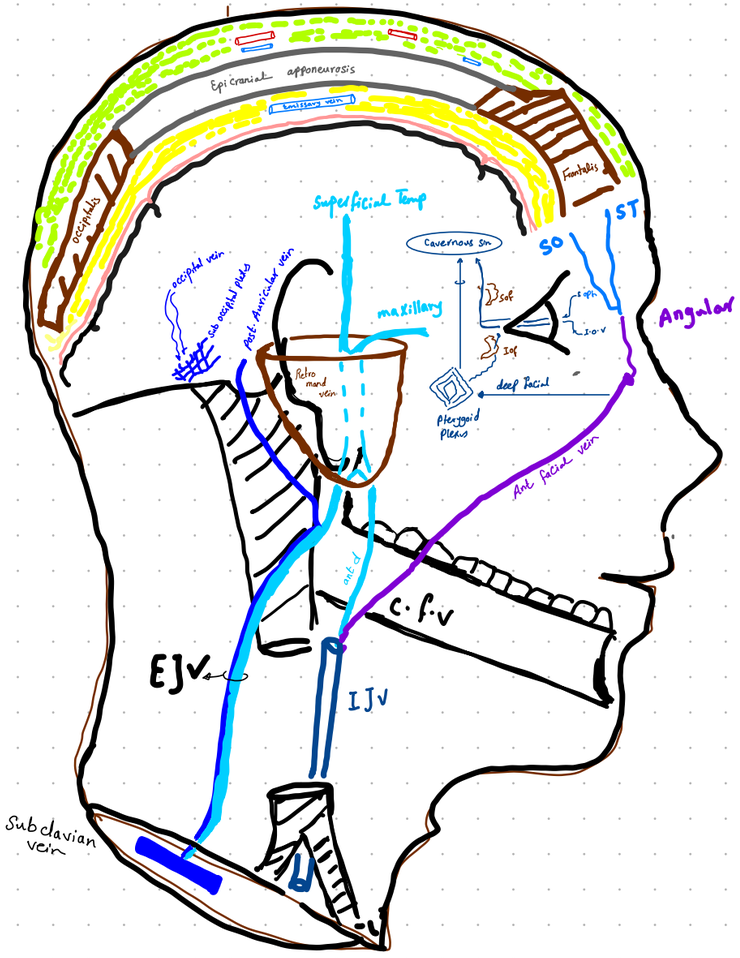

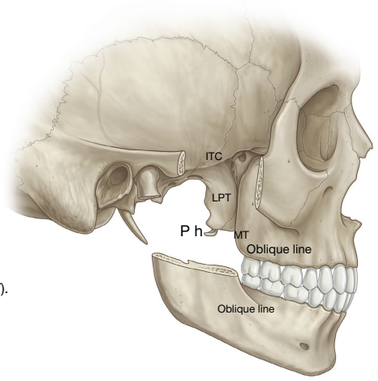

Infra temporal crest (ITC).

Lat pterygoid plate (LPT)

Med pterygoid plate (MPT).

Pterygoid hamulus (PH)

Oblique line (OL).
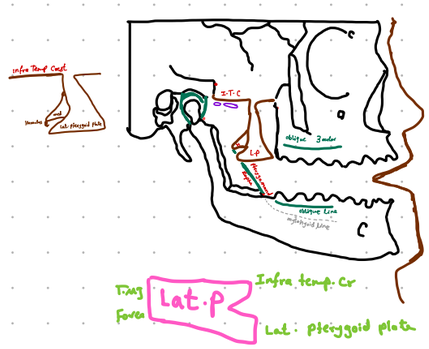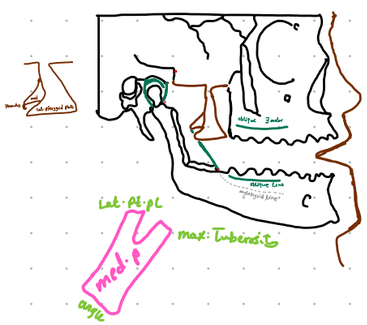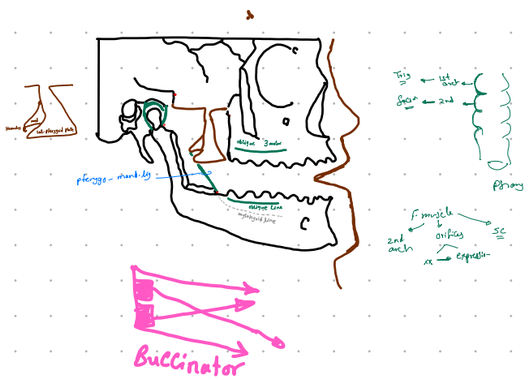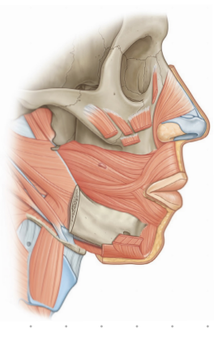
Maxillary tuberosity (MT)